



Photo courtesy of
Richard Green, MD



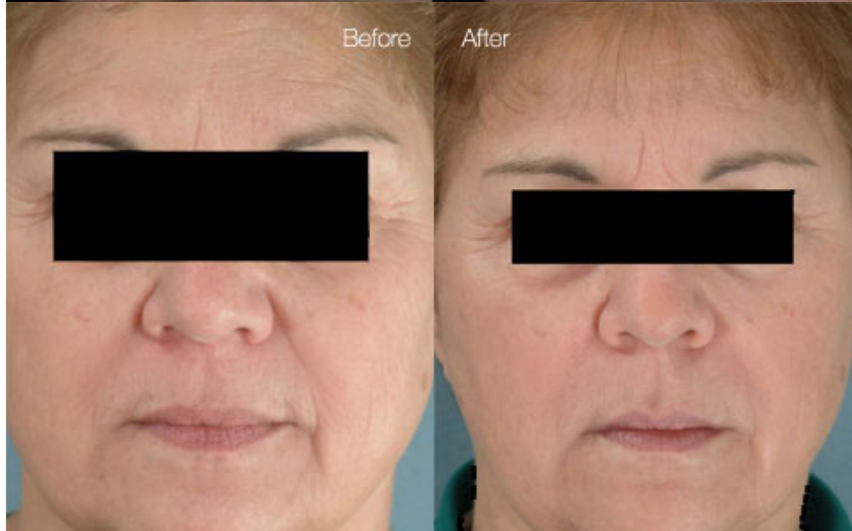

Photo courtesy of
Barry DiBernardo, MD



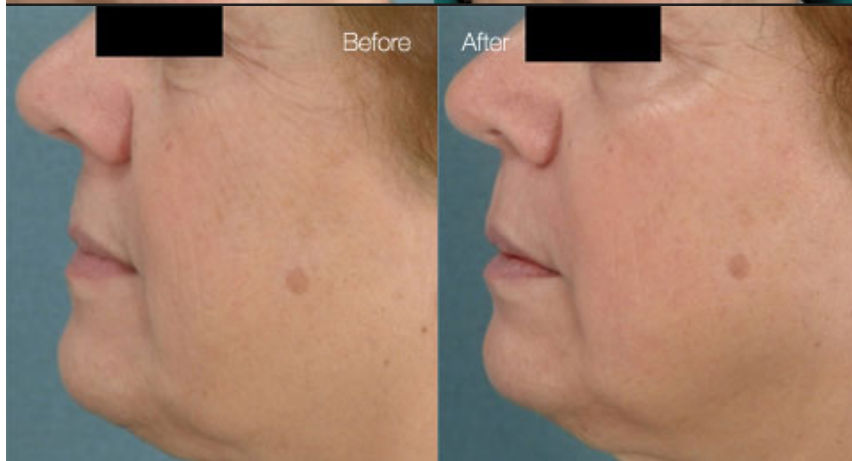

Photo courtesy of
Barry DiBernardo, MD